

SOFT-TISSUE CASE 33. PRESENTATION

A 29-year-old patient presents with hypercalcemia. Radiographs of skull (Fig. 1), fingers (Fig. 2) and shoulder (Fig. 3) are obtained.

What is your diagnosis?

For the diagnosis and discussion see page 179.

Section Editor: Lawrence A. Stein, MD

Submitted by Lawrence A. Stein, MD, Department of Radiology, Royal Victoria Hospital, McGill University, Montreal, Que.

Submissions to Radiology for the Surgeon, soft-tissue section, should be sent to Dr. Lawrence A. Stein, Department of Radiology, Royal Victoria Hospital, 687 Pine Ave. W, Montreal QC H3A 1A1.

© 2000 Canadian Medical Association



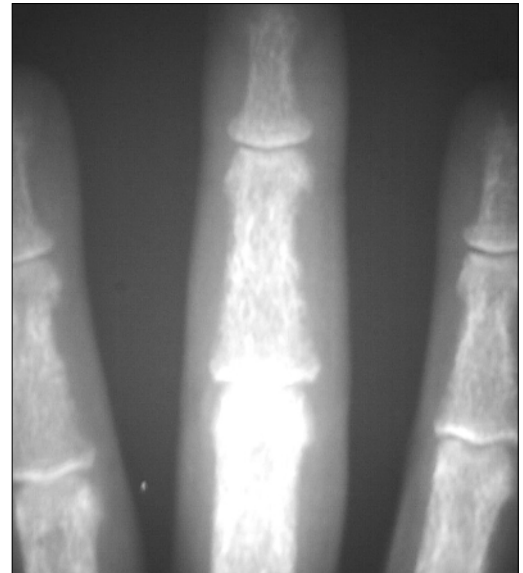

FIG. 2



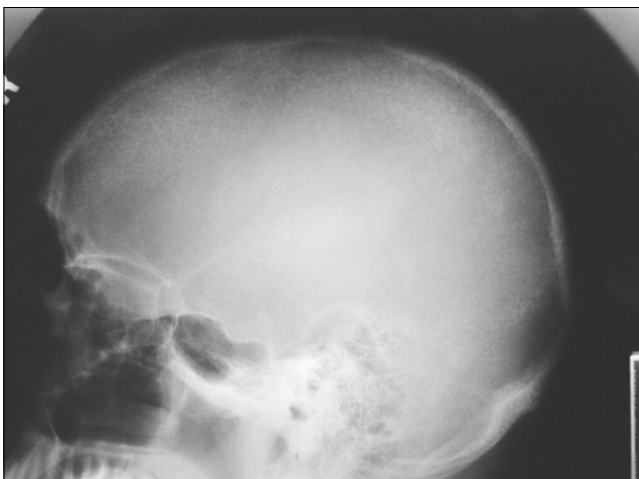

FIG. 1



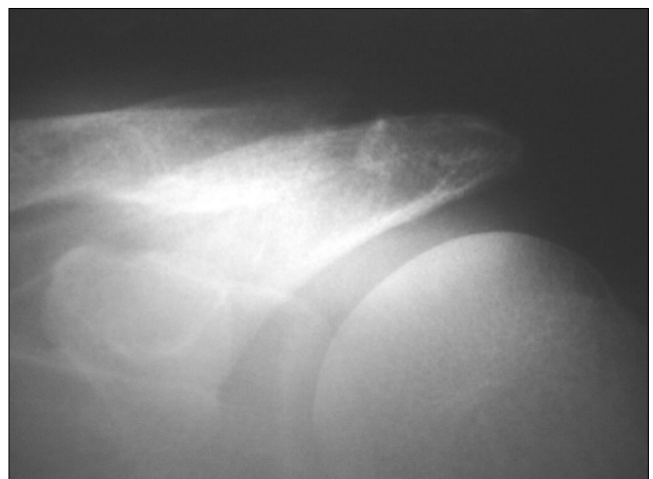

FIG. 3