Continuing Medical Education Formation médicale continue

Radiology for the surgeon

Musculoskeletal case 42

Presentation

A 50-year-old man presented with a slowly enlarging, painless lump in his left groin, which he had first noticed several months earlier. One of the patient's prior radiographs is provided in Figure 1. The radiographs of his pelvis and left hip, performed for investigation of the groin mass, are shown in Figure 2. For further investigation of the abnormality seen on the radiograph, we ob-

L_{AB}

FIG. 1. Radiograph of the left knee of a 50-year-old man, performed several years before the development of the groin mass.

tained computed tomography (Fig. 3) and magnetic resonance imaging (MRI) scans. A coronal short-tau inversion re-

covery (STIR) image from the MRI is shown in Figure 4.

What is the most likely diagnosis?

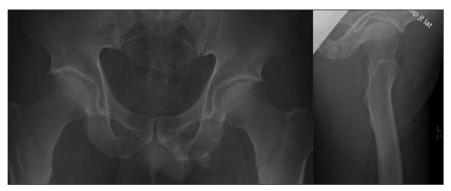

FIG. 2. Radiographs showing an anteroposterior view of the pelvis and lateral view of the left hip.

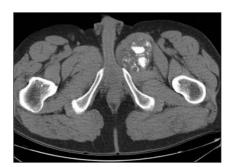

FIG. 3. Computed tomography scan showing a transverse image of the pelvis.

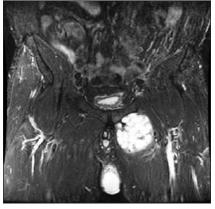

FIG. 4. Coronal short-tau inversion recovery (STIR) image of the pelvis from magnetic resonance imaging.

Submitted by Eric J. Heffernan, MB BCh; Fahad O. Alkubaidan, MD; and Peter L. Munk, MD, from the Department of Radiology, Vancouver General Hospital, Vancouver, BC

Inquiries about this section should be directed to the section editor, Dr. Peter L. Munk, peter.munk@vch.ca. New cases may be submitted for consideration online at http://mc.manuscriptcentral.com/cjs.

Correspondence to: Dr. Peter L. Munk, Professor, Department of Radiology, Vancouver General Hospital and Health Sciences Centre, 855 W 12th Ave., Vancouver BC V5Z 1M9; fax 604 875-4723; peter.munk@vch.ca

Diagnosis

Chondrosarcoma arising from an osteochondroma in a patient with hereditary multiple exostoses (osteochondromatosis)

The radiograph of the knee (Fig. 1) shows the typical appearances of hereditary multiple exostoses: there is undertubulation of the distal femur (called the "Erlenmeyer flask" deformity), and multiple osteochondromas are shown arising from the femur, tibia and fibula.

On the pelvic radiograph (Fig. 2), illdefined, ring-and-arc-like calcification is projected over the left ischium. This is also visible on the lateral view of the left hip. Although a small, sessile osteochondroma is visible below the lesser trochanter of the femur, no definite osteochondroma can be identified arising from the ischium or pubic rami. The CT scan shows a 6-cm mass containing dense, predominantly central calcification (Fig. 3). On MRI (Fig. 4), the mass shows the typical characteristics of a cartilaginous neoplasm: predominantly high signal on the STIR image, with areas of low signal corresponding to septations and calcification. The lesion abuts the superior pubic ramus.

At surgery, we found the mass to be arising from the superior pubic ramus. Histological analysis of the resected specimen revealed low-grade chondrosarcoma.

Hereditary multiple exostoses (HME) is an uncommon skeletal disorder that is inherited as an autosomal dominant con-

dition, with variable penetrance.1 The reported prevalence of HME is between 0.9 and 2.0 per 100 000; however, in some isolated populations such as the Ojibway in Manitoba the prevalence is as high as 1310 per 100 000 people.² Patients usually present in childhood with a deformity or other complications related to osteochondromas such as inflammation in an associated adventitial bursa, nerve or vascular compression, stalk fracture or infarction of the cartilaginous cap.3,4 The osteochondromas found in patients with HME may arise from any bone that forms by enchondral ossification, but they are most commonly located around the knee, in the proximal femur and in the proximal humerus.⁵ Although radiographs often depict osteochondromas of the long bones well, when these lesions involve flat bones such as the pelvis, it can be difficult to identify continuity with the underlying bone.6

Enlargement of osteochondromas rarely continues beyond skeletal maturity, and the presence of an enlarging mass in an adult patient with HME should raise concerns about malignant transformation of an osteochondroma.7 In older literature, the risk of malignant degeneration in HME has been reported to be as high as 25%; however, more recent studies suggest a lifetime risk of less than 5%.89 Degeneration to chondrosarcoma is the typical pattern, although osteosarcoma and malignant fibrous histiocytoma have been reported rarely.7 Osteochondromas arising from the pelvic and shoulder girdles are more likely to undergo sarcomatous transformation.6

References

- Mikawa Y, Watanabe R, Nakashima Y, et al. Cervical cord compression in hereditary multiple exostoses. Report of a case and a review of the literature. Arch Orthop Trauma Surg 1997;116:112-5.
- Black B, Dooley J, Pyper A, et al. Multiple hereditary exostoses: an epidemiologic study of an isolated community in Manitoba. Clin Orthop Relat Res 1993;287:212-7.
- Martin C, Munk PL, O'Connell JX, et al. Malignant degeneration of an osteochondroma with unusual intra-bursal invasion. Skeletal Radiol 1999;28:540-3.
- Brien EW, Mirra J, Luck J. Benign and malignant cartilage tumors of bone and joint: their anatomic and theoretical basis with an emphasis on radiology, pathology and clinical biology. II. Juxtacortical cartilage tumors. Skeletal Radiol 1999;28:1-20.
- Robbin MR, Murphey MD. Benign chondroid neoplasms of bone. Semin Musculoskelet Radiol 2000;4:45-58.
- Murphey MD, Choi JJ, Kransdorf MJ, et al. Imaging of osteochondroma: variants and complications with radiologicpathologic correlation. *Radiographics* 2000;20:1407-34.
- Peterson HA. Multiple hereditary osteochondromata. Clin Orthop Relat Res 1989; 239:222-30.
- 8. Pierz KA, Stieber JR, Kusami K, et al. Hereditary multiple exostoses: one center's experience and review of etiology. *Clin Orthop Relat Res* 2002;401:49-59.
- Porter DA, Simpson AH. The neoplastic pathogenesis of solitary and multiple osteochondromas. *J Pathol* 1999;188:119-25.