# Case Report Étude de cas

# CARCINOIDS OF THE COMMON BILE DUCT: A CASE REPORT AND LITERATURE REVIEW

Alison C. Ross, MD;\* James B. Hurley, MD;\* W. Bruce Hay, MD;† Conrad H. Rusnak, MD;\* Denis M. Petrunia, MSc‡

Carcinoids of the extrahepatic bile ducts and particularly the common bile duct are extremely rare. A 65-year-old woman presented with obstructive jaundice. Laboratory and imaging studies gave results that were consistent with an obstructing lesion in the common bile duct. In this case, a stent was inserted initially to decompress the bile ducts. Subsequently a laparotomy and pancreaticoduodenectomy were performed and a tissue diagnosis of carcinoid of the common bile duct was made. The patient was well with no evidence of recurrence 17 months postoperatively. The authors believe this is the 19th reported case of an extrahepatic bile duct carcinoid.

Les tumeurs carcinoïdes des canaux biliaires extrahépatiques, et en particulier du cholédoque, sont extrêmement rares. Une femme de 65 ans s'est présentée avec un ictère posthépatique. Les tests de laboratoire et les études d'imagerie ont produit des résultats conformes à une lésion obstructive du cholédoque. On a introduit au début un stent pour décompresser les canaux biliaires. On a procédé par la suite à une laparotomie et à une pancréaticoduodénectomie et diagnostiqué une tumeur carcinoïde du cholédoque. La patiente était bien et ne montrait aucun signe de récidive 17 mois après l'intervention. Les auteurs sont d'avis qu'il s'agit du 19e cas signalé de tumeur carcinoïde de canaux biliaires extrahépatiques.

arcinoids of the extrahepatic bile ducts are rare. We present what we believe is only the 19th reported case of a primary carcinoid occurring in the extrahepatic bile ducts, specifically in the common bile duct. The literature on the subject is reviewed briefly.

## CASE REPORT

A 65-year-old diabetic woman was referred to the Victoria General Hospital in Victoria, BC, with obstructive jaundice. The patient had been well until 5 to 6 weeks before admission, at which time she started to have diarrhea, "orange urine" and pruritus and lost 4.5 kg in weight. She had complained

of an unusual throbbing pain in the left upper abdominal quadrant periodically over the past several months. She became jaundiced 1 week later. Relevant medical history included a similar episode of jaundice 2 years previously, which lasted a few days and resolved without treatment. Thirty years earlier, she had undergone a cholecystectomy for multiple gallstones. She denied drinking alcohol and failed to describe any features consistent with the carcinoid syndrome.

On physical examination she was mildly icteric and in no distress. Her body temperature was normal, her heart rate was 76 beats/min and her blood pressure was 160/70 mm Hg. There was tenderness in the epigastric

region but no discrete palpable mass, no rebound tenderness and no guarding. There was no evidence of hepatosplenomegaly. Laboratory investigations gave the following results: leukocyte count  $15.9 \times 10^{9}$ /L, hemoglobin level 121 g/L, serum levels of sodium 138 mmol/L, potassium 3.7 mmol/L, bicarbonate 29 mmol/L, chloride 102 mmol/L, urea 4.0 mmol/L, creatinine 80 µmol/L, total bilirubin 58 µmol/L (26 µmol/L conjugated), alkaline phosphatase 134 U/L, aspartate aminotransferase 61 U/L, γ-glutamyl transferase 188 U/L and amylase 47 U/L.

Abdominal ultrasonography revealed a dilated common bile duct with distal obstruction. Endoscopic

From the \*Department of Surgery, †Department of Pathology and ‡Division of Gastroenterology, Victoria General Hospital, Victoria, BC Accepted for publication July 9, 1998

Correspondence to: Dr. Alison C. Ross, Ste. L9416, The Montreal General Hospital, 1650 Cedar Ave., Montreal QC H3G 1A4

© 1999 Canadian Medical Association (text and abstract/résumé)

retrograde cholangiopancreatography (ERCP) demonstrated an irregular stricture in the lower common bile duct 2 to 3 cm from the papilla of Vater (Fig. 1). A stent was inserted at the site of the stricture and computed tomography (CT) carried out to assess the

possibility of a neoplastic lesion. The CT scan did not demonstrate a mass in the head of the pancreas. The patient's jaundice resolved and laboratory values returned to normal within a few days.

The impression was that this patient, in view of her good health, had

a benign, long-standing stricture secondary to her previous cholecystectomy. She was scheduled to return for stent removal in 2 to 3 months.

Four weeks later she was readmitted with abdominal pain, jaundice and fever, and a diagnosis of cholangitis. At that time laboratory findings were as follows: leukocyte count 11.2 × 10°/L, hemoglobin level 113 g/L, and serum levels of sodium 137 mmol/L, potassium 3.6 mmol/L, bicarbonate 29 mmol/L, chloride 100 mmol/L, urea 3.0 mmol/L, creatinine 80 µmol/L, total bilirubin 74 μmol/L (conjugated 52 μmol/L), alkaline phosphatase 148 U/L, aspartate aminotransferase 170 U/L and amylase 29 U/L. The ERCP was therapeutic, enabling drainage of pus from the proximal bile duct, as well as clearly demonstrating the common bile duct stricture again. The patient was referred to a general surgeon and after assessment at laparotomy, she underwent a pancreaticoduodenectomy.

Postoperatively, she progressed well for 6 days when she experienced abdominal pain, fever and shortness of breath. Two fluid collections were found in the abdomen. One was drained with CT guidance, and the fluid obtained was old, sanguineous, bile-tinged fluid. No definite anastomotic leak was found. The other fluid collection was diagnosed as a hematoma, which slowly resolved. The patient was discharged home 24 days after operation and was well at follow-up 17 months postoperatively.

#### PATHOLOGICAL FINDINGS

Examination of the tissue revealed a constricted area of the distal common bile duct, which was surrounded by a firm yellowish grey mass. Histologic examination (Fig. 2) showed an infiltrating tumour in the wall of the common bile duct, which was composed of nu-

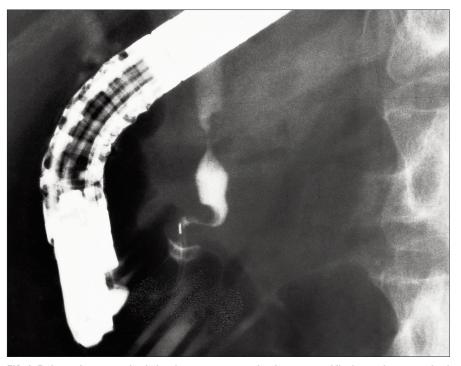

FIG. 1. Endoscopic retrograde cholangiopancreatogram showing common bile duct stricture proximal to the ampulla of Vater.

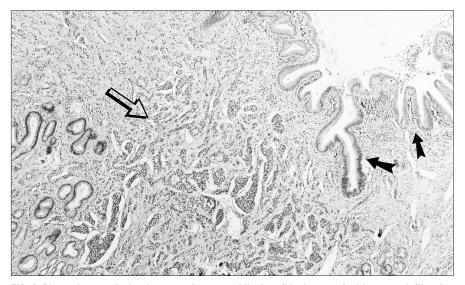

FIG. 2. Photomicrograph showing normal common bile duct (black arrows) with tumour infiltration (open arrow) (hematoxylin–eosin stain).

merous sheets and nests and cords of cells. In some areas tubules had formed. The cells contained a moderate amount of pale granular cytoplasm. Nuclei were central and uniform in appearance. They showed some clumping of chromatin and had small nucleoli. Mitoses were infrequent. The tumour was infiltrating into the immediately adjacent pancreatic tissue, but the resected margins were negative for tumour cells. The tumour had a neuroendocrine appearance. Perineural and lymphatic invasion was noted. All lymph nodes were negative for malignant cells. Immunoperox-

idase staining was strongly positive for chromogranin and the tumour was also positive for neuron-specific enolase. The final diagnosis was carcinoid of the common bile duct with perineural and lymphatic invasion.

## **DISCUSSION**

Carcinoids of the extrahepatic bile ducts are extremely rare, with only 18 previously reported cases. The term "carcinoid tumour" was first used by Oberndorfer in 1907¹ to denote a "carcinoma-like" lesion with no ma-

lignant qualities. Carcinoids are derived from enterochromaffin cells, which are also known as Kulchitsky's cells. These cells are located in the bases of Lieberkühn's crypts.

These cells are also known as argentaffin cells because of their affinity for silver staining compounds. Carcinoids can occur anywhere in the distribution of these cells, which are found scattered among the organs and mucosa of the entire digestive system as well as other body systems.<sup>2,3</sup> They are found quite frequently in the ileum and appendix,<sup>3-8</sup> where propor-

Table I

Previous Case Reports of Biliary Tract Carcinoids

Series	Age, yr/sex	Symptoms	Site	Metastases	Postop status
Davies, 1959 <sup>13</sup>	?	?	CBD/PD	Liver	Alive 20 yr
Pilz, 1961 <sup>14</sup>	55/F	Lethargy	CBD	No	?
Little, Gibson and Kay, 1968 <sup>4</sup>	41/F	Pain, jaundice	Proximal CBD	Portal vein invasion	Died 3 wk ?PE
Godwin, 1975 <sup>5</sup>	?	?	BD	Liver	Died 1 d
Bergdahl, 1976 <sup>2</sup>	79/F	None	Distal CBD	No	Died of pneumonia
Judge, Dickman and Trapukdi, 1976 <sup>15</sup>	19/M	Pain, jaundice	HDs	Liver	Died 6 d
Gerlock and Muhletaler, 1979 <sup>6</sup>	32/M	Recurrent painless jaundice	CBD	No	?
Vitaux et al, 1981 <sup>3</sup>	30/M	Jaundice	CBD	Lymph nodes	Alive 48 mo
Abe et al, 1983 <sup>16</sup>	64/M	Abdominal pain	CBD	Liver	Died 10 mo
Alexander, Thomson and Kune, 1986 <sup>9</sup>	64/F	Melena, hematemesis	BD	No	Alive 8 mo
Jutte et al, 198717	62/M	Back pain	CBD	No	Alive 25 mo
Bickerstaff and Ross, 1987 <sup>18</sup>	57/F	Jaundice, lethargy	CBD	No	Alive 6 mo
Fujita et al, 198910	55/F	RUQ pain	CHD	No	Alive 6 mo
Angeles-Angeles, Quintanilla-Martinez and Larriva-Sahd, 1990 <sup>11</sup>	39/F	Jaundice, pain, nausea, vomiting, diarrhea	CBD	Hilar lymph nodes	Alive 42 mo
Brown, Henderson and Kennedy, 1990 <sup>12</sup>	35/F	Painless jaundice, pruritus	HD	No	Alive 7 d
Barron-Rodriguez et al, 1991 <sup>7</sup>	36/M	Jaundice, fever, pain, pruritus	CHD	Liver	Died 4 d
Rugge et al, 1992 <sup>19</sup>	64/F	Biliary colic, jaundice	CBD/CD	No	Alive 12 mo
Gembala et al, 1993 <sup>20</sup>	28/M	Jaundice, pruritus	CHD	No	?
Current report	65/F	Jaundice, pruritus	CBD	No	Alive 17 mo

tionally, more Kulchitsky's cells are found. The biliary tree has sparse numbers of Kulchitsky's cells.<sup>7,9,10</sup> It has been suggested that there is a predisposition to the formation of carcinoids in the biliary tree, caused by chronic inflammation. The process of inflammation in the biliary tree is thought to result in intestinal metaplasia of the biliary mucosa, which causes a relative increase in the number of Kulchitsky's cells in this area.<sup>9-12</sup>

All extra-appendiceal carcinoids have variable malignant potential. 5,7,9 Carcinoids are composed of multipotential cells with the ability to secrete numerous hormonal substances, and vasoactive peptides. These substances give rise to the clinical features that constitute the carcinoid syndrome. To date, however, there has been no reported case of an extrahepatic bile duct carcinoid being associated with the carcinoid syndrome. Of utmost importance is the primary malignant potential of these tumours, rather than the presence of the carcinoid syndrome.

In reviewing the literature (Table I<sup>2-7,9-20</sup>) we found that the average age of patients was 47.5 years (range from 19 to 79 years) with a male-female distribution of 43.7% to 56.3%. The predominant symptoms experienced were jaundice, abdominal pain and pruritus. Laboratory investigations were not included in all the previous case reports, but it was evident that the most common laboratory abnormality was an increase in the serum bilirubin level, with a predominant conjugated fraction, and an increase in the serum alkaline phosphatase and γ-glutamyl transferase levels.

Abdominal ultrasonography demonstrated dilated intrahepatic or extrahepatic ducts in all cases in which it was performed. Other imaging studies that have been used to aid in diagnosis include CT, ERCP, percutaneous transhepatic cholangiography (PTC) and

angiography. However, the precise diagnosis of a carcinoid of the common bile duct or other extrahepatic ducts is rarely made without direct histologic and immunochemical examination of the tissue in question.

Of the 18 previously reported cases, 13 were found to have their origin in the common bile duct and 5 had their origin in the common hepatic duct, most frequently at the junction of the left and right hepatic ducts. In our case the tumour arose in the common bile duct. Ten of the previous cases had no evidence of metastatic disease, whereas 5 had liver metastases, 2 had lymph-node metastases and 1 showed portal vein invasion.

The treatment of carcinoids of the extrahepatic bile ducts is surgical excision when possible, based on the exact location of the tumour and the extent of spread at the time of presentation.<sup>3,4,9,10</sup> In our case a pancreatico-duodenectomy was successfully performed with en bloc resection of the tumour and surrounding structures.

Radiotherapy is considered to be of little benefit in the treatment of carcinoids.<sup>7,9,10</sup> The experience with chemotherapy of carcinoids in the extrahepatic bile ducts is limited to one case.<sup>18</sup> However, it is reported to be of "some benefit" in the treatment of carcinoids occurring in other anatomic locations.<sup>7,10</sup> Clearly, the use of this type of therapy will require further investigation.

The prognosis of these tumours is difficult to establish because of our limited experience with them. The literature demonstrates that of the 18 previously reported cases (Table I), 15 provided survival data. Of those, 9 patients were alive (range from 7 days to 20 years); 6 patients died, 4 of them postoperatively. One patient died of suspected pulmonary embolism, 3 weeks postoperatively.

Three patients died 1, 4 and 6 days postoperatively; the cause of these deaths was not reported. One patient died of pneumonia and the diagnosis of biliary tract carcinoid was made incidentally at autopsy. One patient died 10 months after diagnosis of metastases to the liver.

Because of the rarity of carcinoids of the extrahepatic bile ducts, it is difficult to accurately and adequately assess the natural history of this tumour, its malignant potential, the response to different types of therapy and the overall prognosis and survival after treatment. This can only be achieved with continued detailed reporting of single cases, including responses to treatment and long-term follow-up.12 Only with additional information from further case reports can rational and reasonable conclusions be drawn regarding the appropriate treatment and prognosis for this rare tumour.

#### References

- 1. Oberndorfer S. Karzinoide Tumoren des Dunndarms. *Frankf Z Pathol (Wiesbaden)* 1907;1:426-32.
- Bergdahl L. Carcinoid tumours of the biliary tract. Aust NZJ Surg 1976;46: 136-8.
- 3. Vitaux J, Salmon RJ, Languille O, Buffet C, Martin E, Chaput JC. Carcinoid tumor of the common bile duct. *Am J Gastroenterol* 1981;76(4):360-2.
- Little JM, Gibson AA, Kay AW. Primary common bile-duct carcinoid. Br J Surg 1968;55:147-9.
- 5. Godwin JD. Carcinoid tumors: an analysis of 2,837 cases. *Cancer* 1975; 36:560-9.
- 6. Gerlock AJ, Muhletaler CA. Primary common bile duct carcinoid. *Gastrointest Radiol* 1979;4:263-4.
- 7. Barron-Rodriguez LP, Manivel JC, Mendez-Sanchez N, Jessurun J. Carci-

- noid tumor of the common bile duct: evidence for its origin in metaplastic endocrine cells [review]. *Am J Gastroenterol* 1991;86(8):1073-6.
- 8. Thompson GB, van Heerden JA, Martin JK Jr, Schutt AJ, Ilstrup DM, Carney JA. Carcinoid tumors of the gastrointestinal tract: presentation, management, and prognosis. *Surgery* 1985;98(6):1054-62.
- Alexander IA, Thomson KR, Kune GA. Primary common bile duct carcinoid: demonstration by computerised tomography, ultrasonography and angiography. *Australas Radiol* 1986; 30:34-7.
- Fujita N, Mochizuki F, Lee S, Satoh K, Kobayashi G, Yano A, et al. Carcinoid tumor of the bile duct: case report. Gastrointest Radiol 1989;14(2):151-4.
- 11. Angeles-Angeles A, Quintanilla-Martinez L, Larriva-Sahd J. Primary carci-

- noid of the common bile duct: immunohistochemical characterization of a case and review of the literature. *Anat Pathol* 1990;96:341-4.
- 12. Brown WM, Henderson JM, Kennedy JC. Carcinoid tumor of the bile duct: a case report and literature review. *Am Surg* 1990;56:343-6.
- Davies AJ. Carcinoid tumours (argentaffinomata). Ann R Coll Surg 1959;25:277-92.
- Pilz E. Über ein Karzinoid des Ductus choledochus. Zbl Chir 1961;86:1588-90.
- Judge DM, Dickman PS, Trapukdi BS. Nonfunctioning argyrophilic tumor (apudoma) of the hepatic duct. Am J Clin Pathol 1976;66:40-5.
- Abe V, Itoh H, Yoshida M, Suzuki S, Kushibashi T, Kiriyama S, et al. Carcinoid tumor of the common bile duct.

- Report of a case. Stomach Intestine 1983;18:543-8.
- 17. Jutte DL, Bell RH Jr, Penn I, Powers J, Kolinjivadi J. Carcinoid tumor of the biliary system. Case report and literature review. *Dig Dis Sci* 1987;32(7): 763-9.
- 18. Bickerstaff DR, Ross WB. Carcinoid of the biliary tree: a case report and review of the literature. *J R Coll Surg Edinb* 1987;32:48-51.
- 19. Rugge M, Sonego F, Militello C, Guido M, Ninfo V. Primary carcinoid tumor of the cystic and common bile ducts [review]. *Am J Surg Pathol* 1992;16(8):802-7.
- Gembala RB, Arsuaga JE, Friedman AC, Radecki PD, Ball DS, Hartman GG, et al. Carcinoid of the intrahepatic ducts [review]. Abdom Imaging 1993;18(3):242-4.

# **SESAP Critique / Critique SESAP**

## **ITEM 245**

The computed tomogram and upper gastrointestinal series show a sharp cut off of the fourth portion of the duodenum where the superior mesenteric artery crosses the duodenum. Although superior mesenteric artery syndrome is most commonly associated with weight loss, the syndrome may occur in children and young adults as a developmental abnormality. When the entity occurs after sudden weight loss, instituting adequate nutrition frequently reverses the process, but has no role in a person of normal size. Two surgical procedures have gained acceptance. Lysis of the ligament of Treitz with derotation of the gut seems to be favored in children. Duodenojejunostomy is a highly curative safe procedure and has fewer long-term side effects than gastrojejunostomy.



#### References

**245/1.** Gustafsson L, Falk A, Lukes PJ, Gamklou R: Diagnosis and treatment of superior mesenteric artery syndrome. Br J Surg 71:499-501, 1984

**245/2.** Marchant EA, Alvear DT, Fagelman KM: True clinical entity of vascular compression of the duodenum in adolescence. Surg Gynecol Obstet 168:381-386, 1989