Musculoskeletal case 18. Presentation

A 55-year-old man was referred to hospital because of sacral pain. He had a history of a rectal tumour that had been resected 10 years earlier and he had undergone adjuvant radiotherapy to the rectum. Over the last 6 months he had lost weight and suffered increasingly severe sacral pain. A plain radiograph of the pelvis showed increased density in the lower sacrum and coccyx and slight fragmentation inferiorly (Fig. 1). Surgical clips were noted lying anterior to the sacrum, in keeping with the history of rectal surgery. Axial computed tomography through the pelvis confirmed the markedly increased density of the sacrum with fragmentation inferiorly (Fig. 2). No associated soft-tissue mass was identified. More proximally, it was possible to identify the



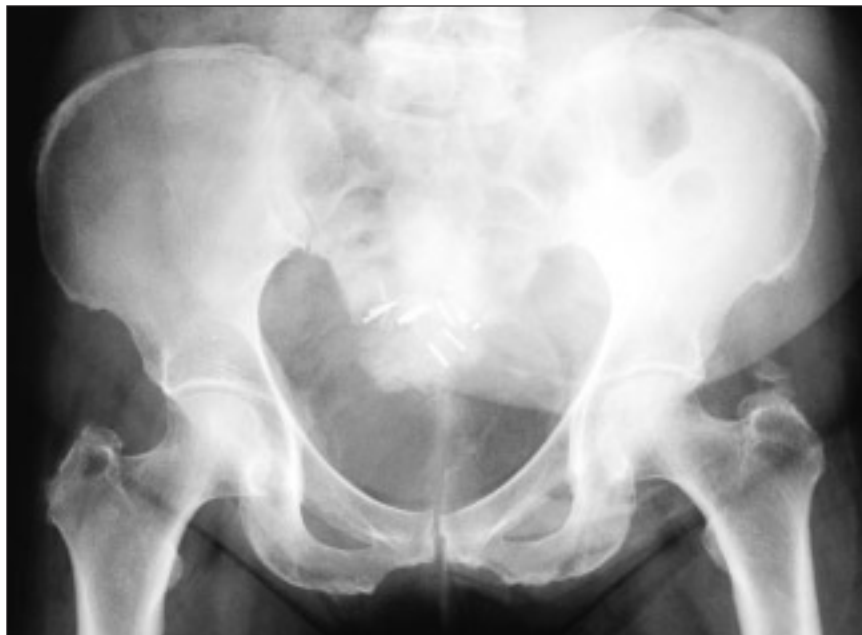

FIG. 1.



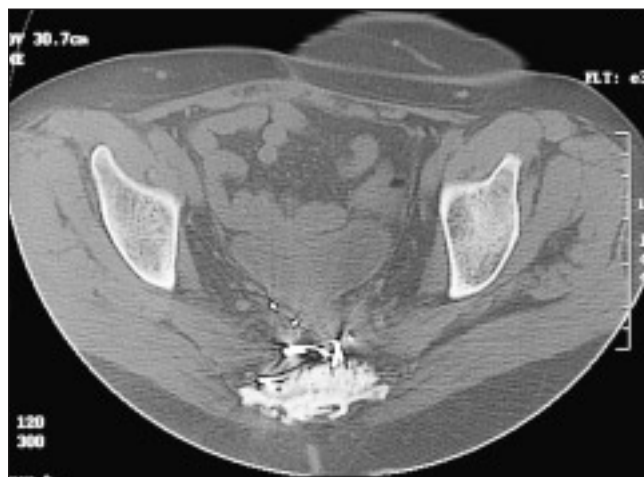

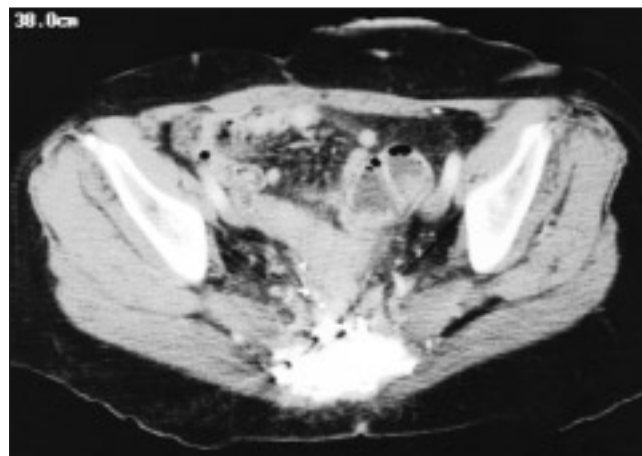

A
FIG. 2.

B

Section Editor: Peter L. Munk, MD

Submitted by William C. Torreggiani, MB, Khalid Al-Ismail, MB, Peter L. Munk, MD, and Mark J. Lee, BSc, Department of Radiology, Vancouver General Hospital, Vancouver, BC

Inquiries about this section should be directed to Dr. Peter L. Munk, Professor, Department of Radiology, Vancouver General Hospital and Health Sciences Centre, 855 West 12th Ave., Vancouver BC V5Z 1M9.

© 2001 Canadian Medical Association



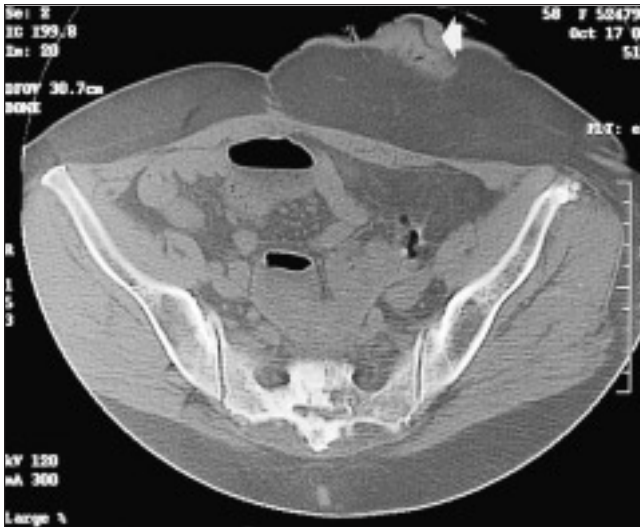

FIG. 3.

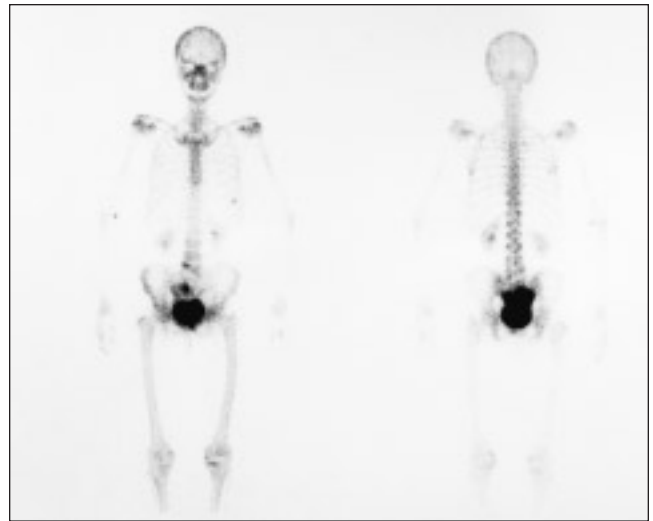

FIG. 4.

affected-normal sacral interface (Fig. 3). A colostomy was identified in the left iliac fossa (white arrow). An iso-

topo bone scan demonstrated marked uptake of isotope within the sacrum, most marked posteriorly (Fig. 4).

What is the diagnosis?
For the answer and discussion see [page 346](#).

NOTICE OF CHANGE OF ADDRESS AVIS DE CHANGEMENT D'ADRESSE

To ensure that you continue to receive the *Canadian Journal of Surgery* without interruption, please fill in and mail this form before you move.

Avant de déménager, assurez-vous de recevoir sans interruption le *Journal canadien de chirurgie* en complétant et en expédiant le formulaire suivant.

Please print / En lettres moulées, svp

Name / Nom

Old address / Ancienne adresse

New address / Nouvelle adresse

Date effective / Date en vigueur

Subscribers please mail to: Member Service Centre, Canadian Medical Association, 1867 Alta Vista Dr., Ottawa ON K1G 3Y6.

Abonnés, veuillez expédier au : Centre des services aux membres, Association médicale canadienne, 1867, prom Alta Vista, Ottawa ON K1G 3Y6.

US address changes / Envoyer les changements d'adresse américaine à : International Media Services (IMS) of New York, 100 Walnut St., #3, PO Box 1518, Champlain NY 12919-1518.