# Compartment syndrome-induced microvascular dysfunction: an experimental rodent model

Abdel-Rahman Lawendy, MD<sup>\*†‡§</sup> David W. Sanders, MD, MSc<sup>\*†‡</sup> Aurelia Bihari, MSc<sup>†§</sup> Neil Parry, MD<sup>‡¶\*\*</sup> Daryl Gray, MD<sup>‡¶</sup> Amit Badhwar, PhD<sup>†§¶</sup>

From the \*Division of Orthopaedic Surgery and the †Department of Medical Biophysics, University of Western Ontario, the ‡Trauma Program, London Health Sciences Centre, the §Centre for Critical Illness Research, Lawson Health Research Institute, the ¶Division of General Surgery and the \*\*Division of Critical Care, Department of Medicine, Schulich School of Medicine and Dentistry, University of Western Ontario, London, Ont.

Accepted for publication Mar. 23, 2010

#### Correspondence to:

Dr. A.-R. Lawendy Victoria Hospital, Rm. A6-142 London Health Sciences Centre 800 Commissioners Rd. E London ON N6A 5G5 arlawend@uwo.ca

DOI: 10.1503/cjs.048309

**Background:** Acute compartment syndrome (CS) is a limb-threatening disease that results from increased intracompartmental pressure. The pathophysiologic mechanisms by which this occurs are poorly understood. This study was designed to measure the effects of increased intracompartmental pressure on skeletal muscle microcirculation, inflammation and cellular injury using intravital videomicroscopy (IVVM) in a clinically relevant small animal model.

**Methods:** We induced CS in 10 male Wistar rats (175–250 g), using a saline infusion technique. Intracompartmental pressure was controlled between 30 and 40 mm Hg and maintained for 45 minutes. After fasciotomy, the extensor digitorum longus muscle was visualized using IVVM, and perfusion was quantified. We quantified leukocyte recruitment to measure the inflammatory response. We measured muscle cellular injury using a differential fluorescent staining technique.

**Results:** The number of nonperfused capillaries increased from 12.7 (standard error of the mean [SEM] 1.4 ) per mm in the control group to 30.0 (SEM 6.7) per mm following 45 minutes of elevated intracompartmental pressure (CS group; p = 0.031). The mean number of continuously perfused capillaries (and SEM) decreased from 78.4 (3.2) per mm in the control group to 41.4 (6.9) per mm in the CS group (p = 0.001). The proportion of injured cells increased from 5.0% (SEM 2.1%) in the control group to 16.3% (SEM 6.8%) in the CS group (p = 0.006). The mean number of activated leukocytes increased from 3.6 (SEM 0.7) per 100 µm<sup>2</sup> in the control group to 8.6 (SEM 1.8) per 100 µm<sup>2</sup> in the CS group (p = 0.033).

**Conclusion:** Early CS-induced microvascular dysfunction resulted in a decrease in nutritive capillary perfusion and an increase in cellular injury and was associated with a severe acute inflammatory component.

**Contexte** : Le syndrome compartimental aigu (SC) est une affection qui met en danger un membre et résulte d'une élévation de la pression intracompartimentale. Les mécanismes physiopathologiques à l'origine du syndrome sont mal compris. Cette étude visait à mesurer les effets de l'élévation de la pression intracompartimentale sur la microcirculation dans les muscles de l'appareil locomoteur, l'inflammation et les lésions cellulaires au moyen de la vidéomicroscopie intravitale (VMIV) dans un modèle d'animal de petite taille pertinent sur le plan clinique.

**Méthodes :** Nous avons provoqué un SC chez 10 rats Wistar mâles (175–250 g) en utilisant une technique de perfusion de solution physiologique. La pression intracompartimentale a été maintenue entre 30 et 40 mm Hg pendant 45 minutes. Après une fasciotomie, nous avons visualisé le muscle extenseur commun des orteils par VMIV et quantifié la perfusion. Nous avons quantifié la mobilisation des leucocytes afin de mesurer la réaction inflammatoire. Nous avons mesuré les lésions des cellules des muscles en utilisant une technique de coloration fluorescente différentielle.

**Résultats** : Le nombre de capillaires non perfusés est passé de 12,7 (erreur type de la moyenne [ETM] 1,4 ) par mm chez les sujets témoins à 30,0 (ETM 6,7) par mm après 45 minutes de pression intracompartimentale élevée (groupe SC; p = 0,031). Le nombre de capillaires perfusés continuellement (et ETM) est passé de 78,4 (3,2) par mm chez les sujets témoins à 41,4 (6,9) par mm chez les sujets du groupe SC (p = 0,001). La proportion de cellules traumatisées est passée de 5,0 % (ETM 2,1 %) chez les sujets témoins à 16,3 % (ETM 6,8 %) chez ceux du groupe SC (p = 0,006). Le nombre moyen de leucocytes activés est passé de 3,6 (ETM 0,7) par 100 µm<sup>2</sup> chez les sujets témoins à 8,6 (ETM 1,8) par 100 µm<sup>2</sup> chez ceux du groupe SC (p = 0,033).

**Conclusion :** Le SC a provoqué rapidement une dysfonction microvasculaire entraînant une baisse de la perfusion capillaire nutritive et une élévation des lésions cellulaires, et a été associé à une composante inflammatoire aiguë sévère.

cute limb compartment syndrome (CS) is characterized by raised pressure within a closed fascial compartment.1-7 If left untreated, CS may lead to tissue necrosis and permanent functional impairment.<sup>4,8-10</sup> The clinical sequelae of CS, first described by Richard von Volkmann in 1875, relates irreversible contractures of the hand to an ischemic process in the forearm; von Volkmann put forward the idea that the pathophysiology of the contracture is caused by arterial insufficiency combined with venous stasis.11 Despite the breadth of research dedicated to understanding the pathophysiology of CS, the mechanisms causing the tissue and microvascular injury associated with acute CS are complex and remain only partly understood. Factors hindering our understanding of CS pathophysiology include the limitations in clinical trials owing to the severe acuity of CS, the absence of a clinically relevant standardized animal model and the difficulty of applying invasive tools to help delineate the pathways that propagate the CS injury at a cellular level.

Intravital videomicroscopy (IVVM) is a modern technique allowing for the visualization and study of microvascular perfusion.<sup>12</sup> This technique has previously been used in the study of ischemia reperfusion, ischemic preconditioning, sepsis and other disease states that may compromise blood flow.<sup>12-16</sup> The purpose of this study was to develop a clinically relevant small animal model of elevated intracompartmental pressure and to employ IVVM to study the microvascular and inflammatory response to CS.

# METHODS

#### Animal description and care

The male Wistar rats used for these experiments had access to food and water ad libitum. All protocols and experiments were conducted in agreement with the Committee on the Care and Use of Laboratory Animals of the Institute of Laboratory Animals Resources, National Research Council, and were approved by the institutional Council on Animal Care.

#### Experimental protocol

Ten rats (175–250 g) were anesthetized with inhalational isoflurane. After induction at 5% isoflurane in a 1:1  $O_2:N_2$  mixture, anesthesia was maintained at 2% isoflurane and titrated to maintain general anesthesia. We cannulated the carotid artery for continuous blood pressure monitoring and fluid replacement to maintain a normal mean arterial pressure of 100 mm Hg. Once the rats were anesthetized, we elevated compartment pressure by slowly infusing isotonic normal saline via a 24-gauge angiocatheter into the anterior compartment of the left hind limb in the experimental (CS) group. Compartment pressure was raised to 30 mm Hg and maintained between 30 and 40 mm Hg for the duration of the protocol. An electronic compartmental

pressure monitoring system (Synthes USA) was inserted into the anterior and then posterior compartments through a 14-gauge angiocatheter. As the pressure rose within the hind limb, both the anterior and posterior compartments became isobaric (both anterior and posterior compartment pressures were raised to 30-40 mm Hg). To test the effect of time on capillary perfusion and cellular injury, we maintained elevated intracompartmental pressure (EICP) for 45 minutes (n = 5) before the release of the EICP via fasciotomy. Control animals (n = 5) underwent the same preparation; however, no saline was infused into the compartmental pressure at control levels for the duration of the experiment before fasciotomy.

#### Surgical technique

The extensor digitorum longus (EDL) muscle was prepared for IVVM, as previously described.<sup>12,16,17</sup> In brief, the exposure of the EDL muscle began by incising the skin over the posterior aspect of the hind limb. We retracted the underlying biceps femoris muscle to expose the tibialis anterior and the lateral gastrocnemius muscles. These muscles were divided to expose the EDL, and the overlying fascia was incised. We applied a suture ligature around the distal tendon of the EDL. We then cut the tendon from its bony insertion to allow the EDL to be reflected onto the microscope stage with its proximal arterial and venous pedicle intact. Once prepared, animals were placed onto the stage of an inverted microscope (Nikon Diaphot 300), and the EDL was reflected onto a slide moistened with saline. A cover slip was placed on top of the EDL, and all exposed tissues were covered with a plastic film to isolate the preparation from the atmosphere and to prevent drying. A heat lamp maintained the EDL muscle temperature (32°C) as well as the core temperature (37°C) of the rat. Care was taken to ensure that the time from fasciotomy to the first microscopy recording was no more than 5 minutes.

#### Intravital microscopy and video analysis

The muscle preparations remained on the microscope with intact circulation postfasciotomy. We randomly chose 5 fields of view within the EDL containing a complete microvascular unit (arteriole, capillary bed and postcapillary venule). These fields were recorded onto video using a 20× objective, for a final magnification of 700× on the monitor. The microscope was connected to a chargedcoupled device camera (Dage-MTI VE1000), a time-date generator (WJ-810, Panasonic) and a computer. Appropriate white light illumination was obtained using fibreoptic guides. One-minute video recording of each field of view was obtained postfasciotomy and stored on the computer for later analysis. We recorded an additional 15 seconds for the nuclear dye staining. This period was limited to reduce exposure to excitation wavelength to preserve the fluorochrome contained within the dyes.

# Perfusion analysis

We determined an index of CS-induced microvascular dysfunction by counting the number of perfused capillaries crossing 3 equidistant parallel lines drawn on the computer monitor perpendicular to the capillary axis and expressed as the number of perfused capillaries by red blood cells per millimetre line length, following our previously validated methodology.12,14-16,18

# Injury analysis

After fasciotomy, we added the fluorescent vital dyes ethidium bromide (EB, 5 µg/mL) and bisbenzimide (BB, 5 µg/mL) to the saline bath, as previously described.<sup>16,19</sup> The topical use of EB and BB does not alter microvascular perfusion and is a reliable technique for cellular labelling in live animals.19

Bisbenzimide, a membrane-permeant dye, stains the nucleus of all cells. Ethidium bromide, a larger molecule, is membrane impermeant and acts to stain the nuclei of cells with injured (permeable) membranes.<sup>16,19</sup> Since EB labels cells with a range of injuries from minor injury (increased permeability) to cellular death, this technique cannot distinguish injury from cell death. Fluorescent illumination with the appropriate filters for EB (Ex = 482 nm; Em = 610 nm) and BB (Ex = 343 nm and Em = 483 nm) were applied. We examined tissue injury in 5 fields of view for animals in the control and CS groups. Cellular injury was expressed as the ratio of EB-labelled nuclei to BB-labelled nuclei (EB:BB).<sup>16,19</sup>

#### Analysis of leukocytes

Leukocyte rolling and adherence were observed in postcapillary venules using the 40× objective (final magnification 1400×) postfasciotomy. The total number of rolling and adherent leukocytes was measured over 30 seconds and expressed as the number per 100 µm<sup>2</sup>. An adherent leukocyte was defined as a cell that remained stationary for a minimum of 30 seconds. Measurements of rolling and adhered leukocytes from each of the 5 fields of view were observed in both the control and CS groups.

# Statistical analysis

196

Statistical analysis consisted of a repeated-measures 2-way analysis of variance (ANOVA) to compare the degree of perfusion, muscle injury, leukocyte rolling and leukocyte adherence with the presence of CS. We considered results to be significant at p < 0.05.

J can chir, Vol. 54, N° 3, juin 2011

#### RESULTS

#### Microvascular dysfunction

The effects of increased duration of EICP on capillary flow are shown in Figure 1. The capillary profile observed in control animals demonstrates predominantly continuous perfusion, representing normal healthy perfusion.

The mean number (and standard errors of the mean [SEM]) of continuously perfused capillaries decreased from 78.4(3.2) per mm in the control group to 41.4(6.9) per mm in the CS group (p = 0.001). Perfusion shifted from a predominantly continuous profile in the control group to an intermittent and nonperfused profile in the CS group. There was an increase in the number of intermittently perfused capillaries from 10.4 (SEM 2.7) per mm in the control group to 31.4 (SEM 6.0) per mm in the CS group (p = 0.021). The number of nonperfused capillaries increased from 12.7 (SEM 1.4) per mm in the control group to 30.0 (SEM 6.7) per mm after 45 minutes of EICP in the CS group (p = 0.031).

#### Inflammation

Leukocyte number and flow characteristics increased in response to CS. The mean number of activated leukocytes increased from 3.6 (SEM 0.7) per 30 seconds in the control group to 8.6 (SEM 1.8) per 30 seconds in the CS

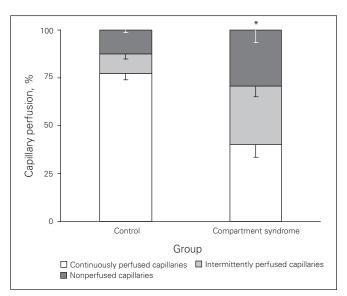

Fig. 1. The effect of elevated intracompartmental pressure on microvascular perfusion measured using intravital videomicroscopy. The graph represents the overall surface microvascular perfusion within the extensor digitorum longus muscle when subject to elevated pressure as a function of time. \*Continuous and intermittently perfused capillaries after 45 minutes (compartment syndrome [CS] group) are significantly different than that in the control group (p = 0.001 and p = 0.021, respectively). \*The number of nonperfused capillaries increased (p = 0.031) in the CS group compared with the control group.

group. Rolling leukocytes increased from 2.5 (SEM 0.7) per 30 seconds in the control group to 4.1 (SEM 0.4) per 30 seconds in the CS group. Adherent leukocytes significantly increased from 1.6 (SEM 0.4) per 30 seconds in the control group to 5.4 (SEM 0.8) per 30 seconds in the CS group (p = 0.022; Fig. 2).

# Tissue injury

Muscle injury was quantified as the ratio of EB:BB stained nuclei and represents the percentage of injured cells per field (Fig. 3). After application of the fluorescent dyes, the control group demonstrated a baseline level of tissue injury (5.0%, SEM 2.1%), presumed to be secondary to tissue handling during surgical preparation. There was a sudden and significant (p = 0.006) increase in the percentage of injured cells (16.3%, SEM 6.8%) in the CS group.

#### Model characteristics

Carotid artery cannulation demonstrated a normotensive model throughout the duration of CS. Mean arterial pressure was maintained within physiologic limits (data not shown).

#### DISCUSSION

We studied the effect of EICP on microvascular perfusion, tissue injury and inflammation in a small animal model of CS using IVVM and nuclear fluorescent dyes. Direct imaging of capillaries demonstrated a significant decrease

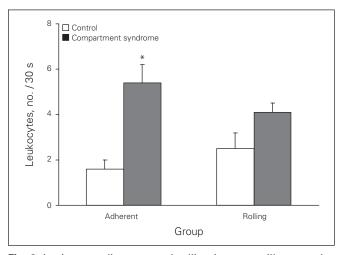

**Fig. 2.** Leukocyte adherence and rolling in postcapillary venules observed in the control group and after 45 minutes of elevated intracompartmental pressure (compartment syndrome group). \*An early and significant (p = 0.022) difference in leukocyte adherence was noted. In inflamed tissue, leukocyte rolling leads to a stationary state in which the leukocyte remains firmly attached to the endothelial cell surface without motion. This high-affinity adhesive interaction (leukocyte sticking or adherence) denotes the absence of movement of the leukocyte along the length of the venule.

in continuously perfused capillaries (p = 0.001) and a significant increase in intermittent and nonperfused capillaries (p = 0.021 and p = 0.031, respectively; Fig. 1). This observation characterizes the early microvascular response to the CS insult. Continuous perfusion is normal physiologic perfusion observed in uninjured microvasculature. The immediate response to CS is a shift to intermittent and nonperfused capillaries. This state of diminished microvascular flow produces a non-nutritive perfusion with compromised gas exchange. Intermittent perfusion demonstrates a marked decrease in red blood cell flow, whereas in nonperfused capillaries red blood cells have no movement. Postfasciotomy, intermittently perfused capillaries may recover flow; however, nonperfused capillaries do not.<sup>20,21</sup>

This microvascular dysfunction is accompanied by a substantial inflammatory response. Activated leukocytes are categorized as rolling or adherent, and we measured them in the postcapillary venule. Leukocyte adherence was significantly increased (p = 0.022) in the CS group compared with the control group. There was no observed difference in leukocyte rolling between groups. After 45 minutes of EICP, the observed leukocyte adherence reflects a relatively early time course for leukocyte accumulation.<sup>18,22</sup> Leukocyte arrest during rolling is triggered by chemoattractants and is mediated by the interaction of integrins and immunoglobulins expressed by endothelial cells.<sup>23,24</sup> The arrest of leukocytes under conditions of flow and the leukocyte recruitment and emigration observed suggests that CS induces a proinflammatory environment. The inflammatory activity seen in this model of CS exceeds the degree of inflammation noted in complete ischemia and

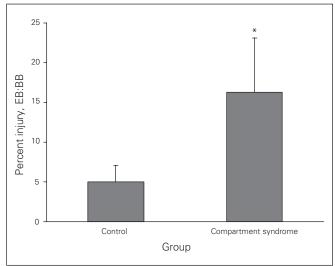

**Fig. 3.** The effect of elevated intracompartmental pressure on parenchymal tissue injury within the extensor digitorum longus muscle. Sham muscles (0 min) have a low baseline level of parenchymal injury, indexed by the number of ethidium bromide (EB)–labelled nuclei relative to the bisbenzimide (BB)-labelled nuclei. \*After 45 minutes of elevated intracompartmental pressure (compartment syndrome CS group) a significant increase (p = 0.006) in muscle cellular injury was noted.

# RECHERCHE

early reperfusion models.<sup>18</sup> The exact role of inflammation in muscle damage in CS is unknown but may contribute to the nonreflow of capillaries as well as cellular injury.

Parenchymal injury was evidenced by the sudden significant increase in the number of EB-labelled nuclei in the CS group compared with the control group (p = 0.006). Ethidium bromide is a fluorescent dye that does not penetrate the cell membrane of uninjured cells.<sup>19</sup> Injured cells develop increased membrane permeability and allow EB to enter the cell and stain the nucleus, thereby reflecting the amount of injury within the capillary networks observed. Whether these cells are able to recover or become functionally viable remains unknown. This technique for detecting injury has been used in vivo for many years in studying microcirculation and ischemia reperfusion.<sup>12,14,16,19</sup>

### Compartment syndrome as low-flow ischemia

After 45 minutes of EICP, nearly all of the capillaries observed in the EDL muscle displayed altered perfusion. Despite microvascular dysfunction in acute CS, some degree of perfusion remains at all times, creating a partial ischemic environment or low-flow ischemia within the limb. This allows neutrophils to be activated immediately, which may contribute to the degree of cellular injury noted.<sup>25,26</sup>

Following complete ischemia, revascularization leading to the reintroduction of oxygen into ischemic tissue results

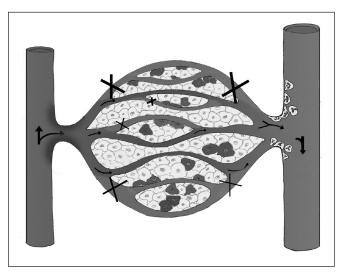

**Fig. 4.** Proposed conceptual model of compartment syndrome (CS)–induced microvascular dysfunction. Oxygenated blood flows from the arteriole through the capillary, unloading oxygen to cells. With elevated compartmental pressure, nonperfused and intermittently perfused capillaries become visible within capillary beds and are ineffective at gas exchange (X), contributing to cellular injury (darkened cells). Furthermore, maintenance of capillary perfusion during CS allows oxygenated blood into the compromised compartment, which may lead to reactive oxygen metabolites contributing to the chemotactic stimuli for the expression and activation of leukocytes. In the postcapillary venule, activated leukocytes that may contribute further to tissue injury can be observed.

in an increase in reactive oxygen metabolites, initiating an acute state of inflammation.<sup>27-29</sup> These reactive metabolites serve as a trigger to increase the overall rate of cellular apoptosis and necrosis.<sup>29</sup> During EICP (30 mm Hg) in a normotensive model with partially sustained perfusion, a concurrent amplification of the inflammatory system from reactive metabolites may occur since oxygenated blood continues to perfuse the compartment, in contrast to complete ischemia. In a murine model comparing complete hind limb ischemia to partial ischemia, Conrad and colleagues<sup>30</sup> reported that partial ischemia causes a significant early increase in the proinflammatory cytokine KC, which is analogous to human interleukin-8 expressing neutrophil chemotactic activity. This finding corroborates the early inflammatory response that we observed in CS, which we believe is physiologically similar to a partial ischemic state. In a canine model comparing complete ischemia to CS, Heppenstall and colleagues<sup>31</sup> observed that the CS stimulus caused severe acidosis and metabolic stress. They also concluded that CS rendered a more severe degree of muscle ultrastructural deteroriation than ischemia alone.<sup>31</sup> Compartment syndrome was found to be more injurious to muscle than complete ischemia, possibly owing to the cytotoxic inflammation induced by this low-flow ischemic state. Our physiologic model of CS included a low-flow ischemic state with associated inflammatory activation and muscle tissue injury (Fig. 4).

# Compartment syndrome modelling

The severity and acuity of CS restricts the study of its pathophysiology in humans. Animal models have been used in the study of CS since 1926, when Jepson published an inaugural study in canines.<sup>11</sup> He experimentally induced CS and detailed the functional benefit of decreasing venous obstruction via fasciotomy. Animal models of acute lower-extremity CS have been developed using various techniques in both large and small animals. Skin fold chambers, arterial occlusion via fogerty balloon, arterial ligation, inflation of latex balloons within compartments, external compression and tourniquet application are some of the techniques published.<sup>32–40</sup> Large animal canine models deemed clinically relevant have induced CS using pressure-controlled autologous blood or plasma infusion into compartments.

In the present study, we used a model with pressurecontrolled isotonic normal saline infusion in a rodent hind limb. We studied the EDL muscle, as it is composed of a mixture of muscle fibre types, with up to 54% of the muscle being fast twitch,<sup>17</sup> similar to human anterior compartment musculature. The EDL preparation has been established in the study of microcirculation,<sup>14-19</sup> its advantages being that it is a deep muscle and sustains minimal mechanical manipulation in its preparation and therefore minimal reactive hyperemia and injury. Most of the muscle remains in situ when its microcirculation is studied. Its surgical preparation does not demonstrate deterioration of perfusion with time and, hence, experimental controls can be easily applied.

The time chosen for EICP (45 min) was based on previous work demonstrating that 1 hour of ischemia in rodents approximates 4 hours of ischemia in humans.<sup>33</sup> The experimental time of 45 minutes was applied to observe the early microvascular response to EICP and its subsequent effects on the surrounding tissue. Small animal models are not identical to metabolic and cellular derangements in humans, and, hence, experimental effects need to be compared with the existing body of literature. This model is reliable and simple to use for the study of microcirculation, inflammation and injury in acute CS and allows for the detailed study of the mechanism underlying CS.

## CONCLUSION

To our knowledge, this study provides the first evidence of the in vivo microvascular perfusion changes that occur with early CS. The use of IVVM in conjunction with fluorescent stains in a small animal model has demonstrated the specific perfusion changes, inflammation and tissue injuries that occur in early CS. These data suggest that the injury process in CS begins early and causes a severe inflammatory response. Further study is required to fully delineate the mechanism causing the severe injuries observed clinically in CS.

#### Competing interests: None declared.

**Contributors:** Dr. Lawendy designed the study and wrote the article. Ms. Bihari acquired the data. All authors analyzed the data, reviewed the article and approved its publication.

#### References

- 1. Tornetta P 3rd, Templeman D. Compartment syndrome associated with tibial fracture. *Instr Course Lect* 1997;46:303-8.
- Matsen FA III, Winquist RA, Krugmire RB Jr. Diagnosis and management of compartmental syndromes. *J Bone Joint Surg Am* 1980;62: 286-91.
- Mubarak SJ, Owen CA, Hargens AR, et al. Acute compartment syndromes: diagnosis and treatment with the aid of the wick catheter. *J Bone Joint Surg Am* 1978;60:1091-5.
- Whitesides TE, Haney TC, Morimoto K, et al. Tissue pressure measurements as a determinant for the need of fasciotomy. *Clin Orthop Relat Res* 1975;(113):43-51.
- Matsen FA. Compartment syndrome: a unified concept. Clin Orthop Relat Res 1975;113:8-14.
- Rorabeck CH, Clarke KM. The pathophysiology of the anterior tibial compartment syndrome: an experimental investigation. *J Trauma* 1978;18:299-304.
- Mabee JR, Bostwick TL. Pathophysiology and mechanisms of compartment syndrome. Orthop Rev 1993;22:175-81.

- Heckman MM, Whitesides TE, Grewe SR, et al. Compartment pressure in association with closed tibial fractures. The relationship between tissue pressure, compartment, and the distance from the site of the fracture. *7 Bone 7 oint Surg Am* 1994;76:1285-92.
- Heckman MM, Whitesides TE Jr, Grewe SR, et al. Histologic determination of the ischemic threshold of muscle in the canine compartment syndrome model. *J Orthop Trauma* 1993;7:199-210.
- McQueen MM, Court-Brown CM. Compartment monitoring in tibial fractures. The pressure threshold for decompression. *J Bone Joint* Surg Br 1996;78:99-104.
- Jepson PN. Ischemic contracture experimental study. Ann Surg 1926; 84:785-95.
- Potter RF, Dietrich HH, Tyml K, et al. Ischemia-reperfusion induced microvascular dysfunction in skeletal muscle: application of intravital video microscopy. *Int J Microcirc Clin Exp* 1993;13:173-86.
- Piper RD, Pitt-Hyde M, Sibbald WJ, et al. Microcirculatory changes in rat skeletal muscle in sepsis. Am 7 Respir Crit Care Med 1996;154:931-7.
- Badhwar A, Bihari A, Dungey AA, et al. Protective mechanisms during ischemic tolerance in skeletal muscle. *Free Radic Biol Med* 2004; 36:371-9.
- Badhwar A, Dungey AA, Harris KA, et al. Limitations of ischemic tolerance in oxidative skeletal muscle: perfusion vs tissue protection. *J Surg Res* 2003;109:62-7.
- Forbes TL, Carson M, Harris KA, et al. Skeletal muscle injury induced by ischemia-reperfusion. *Can J Surg* 1995;38:56-63.
- Tyml K, Budreau CH. A new preparation of rat extensor digitorum longus muscle for intravital investigation of the microcirculation. *Int J Microcirc Clin Exp* 1991;10:335-43.
- Forbes TL, Harris KA, Jamieson WG, et al. Leukocyte activity and tissue injury following ischemia-reperfusion in skeletal muscle. *Microvasc Res* 1996;51:275-87.
- Potter RF, Peters G, Carson M, et al. Measurement of tissue viability using intravital microscopy and fluorescent nuclear dyes. *J Surg Res* 1995;59:521-6.
- Brock RW, Carson MW, Harris KA, et al. Microcirculatory perfusion deficits are not essential for remote parenchymal injury within the liver. *Am J Physiol* 1999;277:G55-60.
- Lawlor DK, Brock RW, Harris KA, et al. Cytokines contribute to early hepatic parenchymal injury and microvascular dysfunction after bilateral hindlimb ischemia. *J Vasc Surg* 1999;30:533-41.
- Harris AG, Skalak TC. Effects of leukocyte capillary plugging in skeletal muscle ischemia-reperfusion injury. *Am J Physiol* 1996;271: H2653-60.
- Campbell JJ, Qin SX, Bacon KB, et al. Biology of chemokine and classical chemoattractant receptors. Differential requirements for adhesion-triggering versus chemotactic responses in lymphoid cells. *J Cell Biol* 1996;134:255-66.
- Campbell JJ, Hedrick J, Ziotnik A, et al. Chemokines and the arrest of the lymphocytes rolling under flow conditions. *Science* 1998;279:381-4.
- Harkin DW, Barros D'Sa AA, McCallion K, et al. Circulating neutrophil priming and systemic inflammation in limb ischaemiareperfusion injury. *Int Angiol* 2001;20:78-89.
- Kurose I, Anderson DC, Miyasaka M, et al. Molecular determinants of reperfusion-induced leukocyte adhesion and vascular protein leakage. *Circ Res* 1994;74:336-43.

# RECHERCHE

- Gute DC, Ishida T, Yarimizu K, et al. Inflammatory responses to ischemia and reperfusion in skeletal muscle. *Mol Cell Biochem* 1998; 179:169-87.
- Lum H, Roebuk KA. Oxidant stress and endothelial cell dysfunction. *Am J Physiol Cell Physiol* 2001;280:C719-41.
- Schlag MG, Harris KA, Potter RF. Role of leukocyte accumulation and oxygen radicals in ischemia-reperfusion-induced injury in skeletal muscle. *Am J Physiol Heart Circ Physiol* 2001;280:H1716-21.
- Conrad MF, David HS, Albadawi H, et al. Local inflammatory and thrombotic responses differ in a murine model of partial and complete hindlimb ischemia/reperfusion. *Surgery* 2005;138:375-81.
- Heppenstall RB, Scott R, Sapega A, et al. A comparative study of the tolerance of skeletal muscle to ischemia. Tourniquet application compared with acute compartment syndrome. *J Bone Joint Surg Am* 1986;68:820-8.
- 32. Sheridan GW, Matsen FA. An animal model of the compartment syndrome. *Clin Orthop Relat Res* 1975;113:36-42.
- Sheridan GW, Matsen FA, Krugmire RB Jr. Further investigation on the pathophysiology of the compartment syndrome. *Clin Orthop Relat Res* 1977;123:266-70.
- 34. Strauss MB, Hargens AR, Gershundi DH. Reduction of skeletal

muscle necrosis using intermittent hyperbaric oxygen in a model of compartment syndrome. *J Bone Joint Surg Am* 1983;65:656-62.

- Mortensen WW, Hargens AR, Gershundi DH. Long term myoneural function after an induced compartment syndrome in the canine hindlimb. *Clin Orthop Relat Res* 1985;(195):289-93.
- Hargens AR, Akenson WH, Mubarek AJ. Fluid balance within the canine anterolateral and its relationship to compartment syndrome. *J Bone Joint Surg Am* 1978;60:499-505.
- Mubarek SJ, Hargens AR, Own CA, et al. The wick catheter technique for measurement of intra-muscular pressure. *J Bone Joint Surg Am* 1976;58:1016-20.
- Matsen FA III, Mayo KA, Krugmire RB, et al. A model compartmental syndrome in man with particular reference to the quantification of nerve function. *J Bone Joint Surg Am* 1977;59:648-53.
- Perler BA, Tohmeh AG, Bulkley GB. Inhibition of compartment syndrome by the ablation of free radical-mediated reperfusion injury. *Surgery* 1990;108:40-7.
- Vollmar B, Westermann S, Menger MD. Microvascular response to compartment syndrome-like external pressure elevation: an in vivo fluorescence microscopic study in the hamster striated muscle. *J Trauma* 1999; 46-1: 91-96.

